pectoralis major



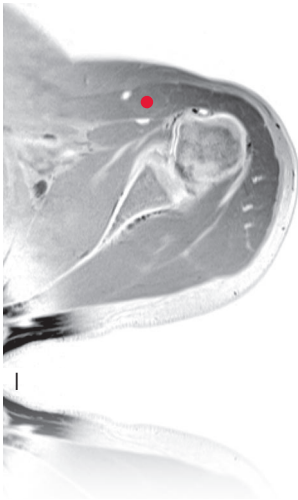

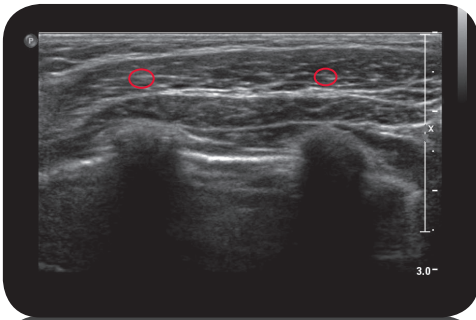

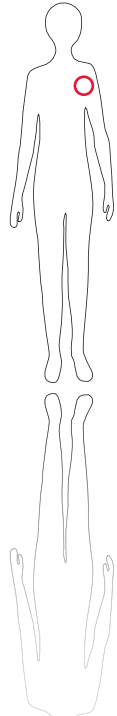

O r i g i n
Ventre-medial part of clav-
icula, membrana sterni.
Cartilage of 2nd to 6th rip.
Rectus sheath.

I n s e r t i o n
Christa tuberculi majoris
humeri

I n n e r v a t i o n
Nn. pectorales

F u n c t i o n
Adduction and medial
rotation of the upper arm
at the shoulder joint. The
clavicular head flexes the
humerus (anteversion),
the sternocostal head ex-
tends the humerus (retro-
version).

Control of Injection
Palpation, sonography

C o m m e n t
Important muscle for up-
per extremity spasticity
and for the indication
painful shoulder.
2-3 injection sites.