peroneus
longus et brevis



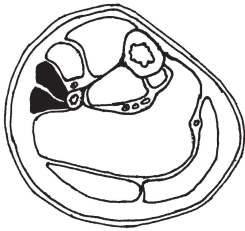

Cross Section

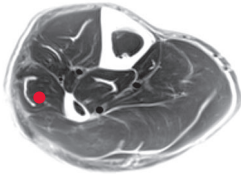

M R I

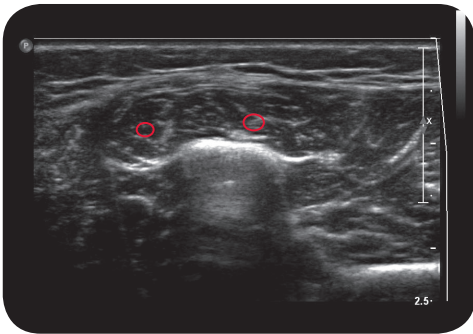

U l t r a s o u n d

*



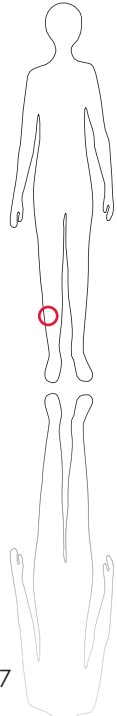

167



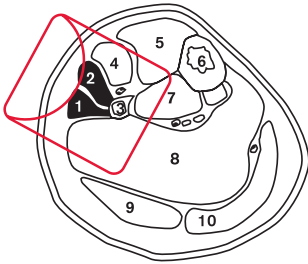

O r i g i n
 Caput fibulae and lateral fibula

I n s e r t i o n
 Caput longum: Os metatarsale I, Os cuneiforme mediale
 Caput brevis: Os metatarsale V

I n n e r v a t i o n
 N. peroneus superficialis (L4-S2)

F u n c t i o n
 Flexion of the foot in the upper ankle joint. Eversion of the foot in the lower ankle joint

Control of Injection
 Sonography, electrical stimulation

C o m m e n t
 The peroneus is a strong pronating muscle in the lower ankle joint. Therefore, it can become a target for BoNT therapy in valgus deformities of the ankle. Keep in mind that spastic or shortened soleus or gastrocnemius may contribute to valgus deformity if the calcaneus bone is out of alignment.



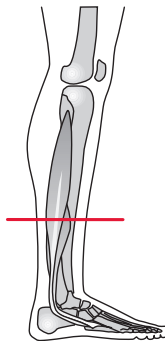

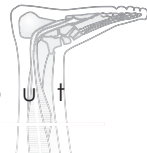

S c o u t