sartorius

\*

Cross Section



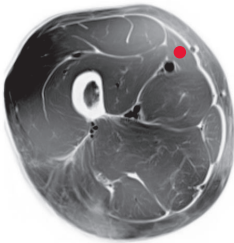

M R I



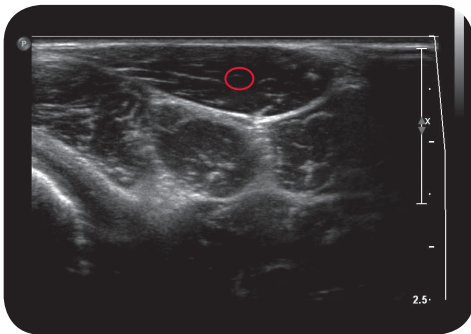

U l t r a s o u n d



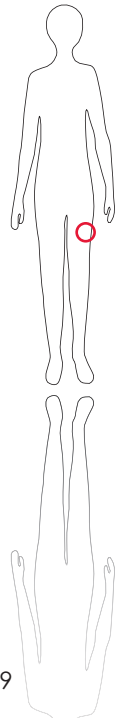

149



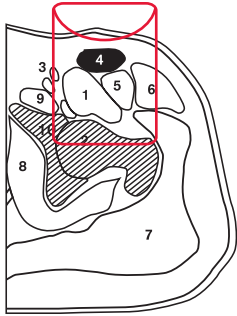

## L e g e n d

1: M. iliopsoas 2: Caput femoris 3: A./V./N. femoris 4: M. sartorius 5: M. rectus femoris 6: M. tensor fascia latae 7: M. gluteus medius et maximus 8: M. obturatorius internus 9: M. pectineus 10: Fossa acetabuli

**O r i g i n**  
Spina iliaca anterior superior

**I n s e r t i o n**  
Condylus medialis tibiae, pes anserinus

**I n n e r v a t i o n**  
N. femoralis (L2-L4)

**F u n c t i o n**  
Flexion, lateral rotation and abduction of the thigh at the hip joint. Flexion and medial rotation of the leg at the knee joint.  
**Control of Injection**  
Sonography, electrical stimulation, EMG

## C o m m e n t

Rare target for intervention. Control muscle bulk with sonography before injection. 1-2 injection sites.